

# Potential hepatoprotection exerted by ginseng against chlorpyrifos-induced hepatotoxicity in albino rats

Bayomy M.F.F., Abdel Samie H. A., Gendia S.E. M.

Dept.of Zoology, Faculty of Science, Menoufia University, Shebin El-Kom, Egypt

Corresponding author e-mail. hanvabdelsamei@yahoo.com

## Abstract

Insecticides gained public reputation and widespread insecticides (OPs) are widely used for a variety of application to control the spread of different insects in agricultural and public health applications (Goel et al., various habitats. However, the deleterious effects of these 2007). The toxicity of OP involving many organs such as chemicals could not be ignored and should be dealt liver and kidney (Cemek et al., 2010) was recorded. Many seriously. The present work was conducted to test the studies attributed the mechanism of organophosphates efficacy of the natural plant ginseng in alleviating toxicity toxicity to neurotoxicity (Karanth et al., 2004), of chlorpyrifos induced hepatotoxicity and changes in some reactive oxygen species (ROS) inducing damage to various serum biochemical parameters. The liver of rats cellular administered chlorpyrifos manifested vacuolization, leucocytic infiltration, hemorrhage and et al., 2006). Aaron (2001) and Clark (2002) indicated that remarkable dilatation of veins. The nuclear chromatin was organophosphorus insecticides inhibit acetylcholinesterase condensed. There was a significant increase in alanin enzyme, resulted in accumulation of acetylcholine in aminotransferase (ALT) while there was a significant preganglionic decrease in albumin, catalase (CAT) and superoxide receptors (muscarinic action), sympathetic preganglionic dismutase (SOD) in the serum of treated rats. Treating synapses including adrenal medulla and neuromuscular animals with ginseng was found in this study to alleviate junctions (nicotinic action). hepatotoxicity and restore the levels of the tested serum Organophosphate insecticides are the most acutely toxic of parameters to nearly normal values.

ALT, albumin, antioxidants.

#### **1. Introduction**

Insecticides are used specifically to kill or control insects' growth by disruption of vital processes via chemical actions. Insecticides use has resulted in several problems such as environmental contamination, risk of poisoning harmless insects and threatening of wildlife and humans. A There aerially (Palmer et al., 2007). Organophosphorus (Newcombe, 1992; Rodgers et al., 1992; Handy et al.,

chlorpyrifos. The organophosphorus insecticide immunotoxicity (Fukuyama et al., 2009) and generation of membranous components coupled with cytoplasmic consumption of endogenous antioxidants store (Sivapiriya and postganglionic parasympathetic

all insecticides to vertebrate animals. Organophosphate Key words: chlorpyrifos, rats, liver, Histology, ginseng, insecticides are nerve poisons that kill the target pest and are toxic to mammals because of essentially irreversible combination with acetylcholinesterase, and esterhydrolyzing enzyme involved in the normal transmission of nerve impulses through nerve tissue. Acetylcholinesterase hydrolyses acetylcholine, the major chemical mediator of nerve impulses across the synaptic junction or to be associated with the production of the potential necessary for nerve action (Gunther and Jeppson, 1960).

are many evidences that organophosphate sprayed insecticide may drift from the areas to which it is compounds cause damage many body systems such as applied into wildlife areas, especially when it is sprayed urinary system (Wedin, 1992), immune system 2002), the cardiovascular system (Baskin and Whitmer, and central nervous system disorders (Van Kampen et al., 1992 and Pimental and Dacosta, 1992), hematological (De-Blaquiere et al., 2000), cytotoxic effects (Li and Zhang, 2002) and direct skeletal muscle fibre necrosis possibly via calcium influx (Bright et al., 1991).

From the histopathological point of view, it was found that chlorpyrifos increased cytoplasmic vacuolization, necrosis and dilatation of sinusoids. Mice treated with 16 mg/kg dimethoate exhibited rupture in some hepatocytes, dark stained hepatocytic nuclei indicating cell pycnosis and Moreover, ginseng has been indicated to have anticancer some hepatocytes had shrinked nuclei (Khogali et al., effects (Park et al., 2004; Xie et al., 2005; Zhang et al., 2005).

In addition, Kerem et al. (2007) observed blood vessels In this concern, it was found that oral administration of congestion of liver of Wistar rats exposed to 25 or 50 mg/ kg fenthion and hepatocytes swelling and vacuolization by 75 or 100 mg/ kg of the same insecticide.

Moreover, Khogali et al. (2005)indicated administration of dimethoate to pregnant rats induced enzymatic changes associated with mild pathomorphological changes in liver and brain. However, Galloway and Handy (2003) explained the immunotoxicity on the basis of inhibition of immune system is through the oxidative damage to immune organs.

Mense et al. (2006) found that the organophosphate insecticides chlorpyrifos and cyfluthrin altered the expression of a subset of genes with diverse functions in primary human astrocytes.

Chlorpyrifos is a broad-spectrum insecticide kills insects upon contact by affecting the normal function of the nervous system. Chlorpyrifos affects the nervous system by inhibiting the breakdown of the neurotransmitter found to reduce hyperglycemia in mice (Attele et al., 2002) acetylcholine (Smegal, 2000). Upon insect exposure, chlorpyrifos binds to the active site of the cholinesterase, which prevents breakdown of acetylcholine in the synaptic diseases (Radad et al., 2004). The present work studied the cleft. The resulting accumulation of acetylcholine in the effect of ginseng on chlorpyrifos-induced hepatotoxicity in synaptic cleft causes overstimulation of the neuronal cells, leading to neurotoxicity and eventually death (Karanth and Pope, 2000).

Chlorpyrifos caused hepatic atrophy (Miyazaki and Hodgson, 1972) and profile of liver marker enzymes and essential trace elements adversely affected in rats subjected three months old and weight  $(120\pm 5 \text{ g})$  were used. to chlorpyrifos (Goel et al., 2000, Goal and Dhawan, 2001). Regarding action of chlorpyrifos, it was found that it inhibits acetylcholinesterase and kills insect pests by disrupting their nervous system. It is highly toxic to birds, fish, aquatic invertebrates, and honeybees (Kidd and James, 1991).

The use of plants or plant extracts to treat diseases is a therapeutic modality. Ginseng, garlic and ginger are examples of botanical sources gaining popularity among modern physicians (Gilani and Rahman, 2005). The active ingredients of ginseng are ginsenosides that are called ginseng saponins. Ginseng was used as a tonic to invigorate week bodies and help restoration of homeostasis. However, current *in vivo* and *in vitro* studies had shown that ginseng exerted beneficial effects in cardiovascular diseases (Wood et al., 1964), immune deficiency (Zhu, 1998), cancer (Yun, 2001) and hepatotoxicity (Lee et al., 2005a, b). Some and chlorpyrifos in the same doses as previous daily for 4 ginseng active ingredients exert beneficial actions on aging weeks. Animals from all treatment groups were sacrificed

2003).

Shin et al. (2000) provided evidence for the antioxidant activity of Asian ginseng and there is evidence that medicinal effect of ginseng was attributed to its protective properties against free radicals attack (Maffei Facino et al., 1999). Ginseng has the ability to scavenge free radicals and to neutralize ferryl ion-induced peroxidation (Bastianetto et al., 2000).

2008).

Korean red ginseng inhibited liver cancer induced by diethylnitrosamine in Wistar rats (Wu and Zhu, 1990) as well as significantly inhibiting lung adenoma induced by that urethane (Yun, 1991). Jeong et al. (1997) observed that administration of red ginseng saponins may potentially recover hepatotoxicity induced by carbon tetrachloride in male Sprague Dawley rats. Ginseng administration was found to improve immune functions, reduce stress-induced ulceration, provide antioxidant effects, inhibit tumor formation and improve oxygen utilization Zhu (1998), prevent myocardial ischemia / reperfusion damage and impairment of endothelial functionally induced by reactive oxygen species arising from hyperbaric oxygen exposure, through an antioxidant intervention (Maffei Facino et al., 1999). A study carried out by Suh et al. (2002) demonstrated reduction of relapse of gastric cancer by ginseng. On the other hand, ginseng berry extract was and some ginseng's active ingredients have beneficial actions on aging, CNS disorders and neurogenerative albino rats.

#### 2. Materials and Methods

Healthy adult male albino rats (Rattus norvegicus) about Animals were kept in special rodent cage for at least one week before starting experimentation. Animals were kept on standard rodent diet and water ad libitium.

Chlorpyrifos was commercially obtained from El-Helb Pesticide and Chemical Company, Free Zone, New Damietta, Egypt. The required concentration was prepared freshly by dilution with corn oil. Ginseng obtained from Pharco Pharmaceuticals, Alexandria, Egypt was prepared in a dose 8.1 mg/kg and given to rats (Human therapeutic dose; Paget and Barnes, 1964).

Animals were divided into control group that fed on normal diet, Ginseng administered group that was orally administered ginseng daily (8.1 mg/kg) for total 4 weeks. Chlorpyrifos treated group that was given chlorpyrifos orally  $(1/10 \text{ LD}_{50}; 13.5 \text{ mg/kg})$  daily for 4 weeks. Chlorpyrifos-ginseng treated group that was given ginseng after 3 and 4 weeks and few animals left for one week posttreatment for recovery test. For histological preparations small pieces of liver were fixed, dehydrated, cleared and mounted. Sections of 5 µm were stained according to Lillie Fulmer (1976). Sera were collected for measurement of serum alanine aminotransferase (ALT), serum albumin, ameliorative effect induced by ginseng. superoxide dismutase (SOD) and catalase activity (CAT). Results were expressed as mean  $\pm$  standard error and analyzed using Microsoft Excel and Student's "t" test using Origin 41 program at levels of significance P 0.05 and 0.01 (Snedecor and Cochran, 1980).

#### 3. Results

## **Histological results**

Examination of liver sections obtained from normal rats and rats given ginseng showed no pathological abnormalities (Fig. 1). Inspections of liver sections obtained from rats administered with chlorpyrifos for three weeks manifested enlargement in the central vein, widening in the sinusoids and enlargement of some nuclei added to the enlargement of bile ductile, inflammatory leucocytic infiltration and Kuppfer cells activation (Fig. 2a & b). After 4 weeks had lapsed on rats subjected to chlorpyrifos administration, the cord-like arrangement of the normal liver cells was lost. In addition, interahepatic blood vessels (portal) were congested. Enlargement of bile ductile, widening of the sinusoidal spaces and activation of Kupper cells were observed (Fig. 2c). Still, hepatocytes exhibited cytoplasmic vacuolization, ill-defined cell boundaries and presence of pyknotic nuclei, lecucocytic infiltration and The level of SOD was significantly decreased (P 0.01) in fatty infiltration (Figs. 2d & e). However, in the recovery period, slight improvement in the hepatic architecture was noticed but the sinusoidal spaces were still widened and activated Kuppfer cells were still evident (Fig. 2f). Inspection of liver sections obtained from rats subjected to the dual treatment (i.e. chlorpyrifos and ginseng) for 3 weeks showed nearly normal central veins and improvement in hepatic architecture in comparison to chlorpyrifos treated group (Fig. 3 a & b). Examination of liver sections obtained from rats treated for 4 weeks exhibited little pathological alterations compared to that of chlorpyrifos treated animals. The condition of hepatocytes was improved and the spaces between sinusoids became better, despite of the appearance of some binucleated cells and slight leucocytic infiltration (Fig. 3 c & d). Sections of the liver of rats one week-post ginseng and chlorpyrifos treatment showing marked improvement of the hepatic structure. Hepatic cells appeared to be arranged in strands radiating from the central vein with no cytoplasmic vacuolization. neither hemorrhage nor leucocvtic infiltration was encountered and the sinusoidal spaces became better (Fig. 3e).

#### **Biochemical results**

#### 1. Changes in serum alanine aminotransferase (ALT)

It was found that administration of ginseng alone had no effect of ALT levels. A significant increase (P 0.01) in serum ALT after 3 and 4 weeks of chlorpyrifos or chlorpyrifos plus ginseng administration in comparison to

controls (Fig. 4). In the recovery period, there was an improvement in serum ALT levels in chlorpyrifos or chlorpyrifos plus ginseng groups. However, significant change between chlorpyrifos and chlorpyrifos plus ginseng groups was recorded where there was an evidence for the

## 2. Changes in serum albumin

Regarding serum albumin, a significant decrease was induced both in chlorpyrifos and chlorpyrifos and ginsengadministered groups (P 0.01) after 3 and 4 weeks. There was an improvement in serum albumin level in all treatment groups in the recovery period (Fig. 5). Figure 5 indicated significant changes between chlorpyrifos and ginseng plus chlorpyrifos- treated rats giving rise to evidence that ginseng exerted an ameliorative action against chlorpyrifos- induced toxicity.

### 3. Catalase activity (CAT)

Administration of ginseng alone caused insignificant increase in catalase level , but chlorpyrifos induced significant decrease (P 0.01) in the enzyme level after 3 and 4 weeks. However, rats administered with ginseng together with chlorpyrifos exhibited significant decrease (P 0.01) in the enzyme only after 3 weeks in comparison to control. During the recovery period there was an improvement in the catalase enzyme level in chlorpyrifos and ginseng with chlorpyrifos (Fig. 6).

### 4. Superoxide dismutase activity (SOD)

all treatment groups in comparison to control rats. However, in the recovery period there was an improvement in the enzyme activity in all groups (Fig. 7). However, the level of the enzyme indicated significant changes between ginseng and ginseng plus chlorpyrifos pointing out to the extent of protection given by ginseng.

#### 4. Discussion

Although insecticides are used to kill insects, they can carry harmful effects to animals and humans. Organophosphates are of very high toxicity to mammals (Pimentel and Lehman, 1993). In this work alteration in liver histology was induced by chlorpyrifos in the form of loss of normal architecture, cytoplasmic vacuolization, blood vessel congestion, fatty changes, leucocytic infiltration, condensed nuclei and activation of Kuppfer cells. Similar results were obtained by El-Durssi et al. (2006) who found cell hypertrophy with stenosis of the sinusoids, congestion of blood vessels, necrosis and hemorrhagic spots on the subcapsular spaces.

In the present study, a remarkable cytoplasmic vacuolation of the hepatocytes and dilatation of sinusoids were observed by chlorpyrifos treatment. Coincides with these that was recorded by Goel et al. (2005) who found that chlorpyrifos intoxication caused cytoplasmic vacuolation, necrosis and ballooning of the hepatocytes and dilatation of

Fig. 1: Section in the liver of a control rat showing the basic structure: central vein (CV), hepatocytes (H), blood sinusoids (S) and Kupffer cells (arrowhead). X200

Fig. 2a: Section in the liver of a rat treated with chlorpyrifos for 3 weeks showing enlarged central vein (CV), giant nucleus (Gn) and widened sinusoids (S). X400

Fig. 2b: Section in the liver of another rat treated with chlorpyrifos for the same pervious mentioned period showing enlarged and proliferated bile s (BD), leucocytic infiltration (Li), slight vacuolization and activated Kupffer cells (arrowhead). PV: Portal vein. X400

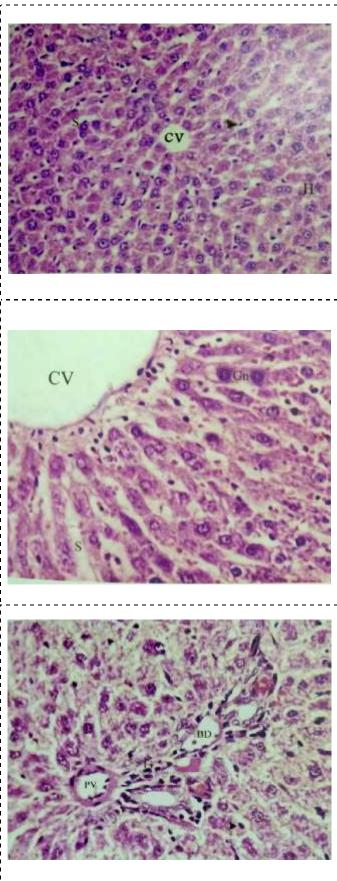

Fig. 2c: Section in the liver of a rat treated with chlorpyrifos for 4 weeks showing disruption of the normal hepatic strands pattern, congested portal vein (PV), enlarged bile ductule (BD), widened sinusoids (S) and activated Kupffer cells (arrowhead). X400

Fig. 2d: Section in the liver of a rat treated with chlorpyrifos for 4 weeks showing loss of the characteristic hepatic architecture added to the cytoplasmic vaculation (C) and the presence of pyknotic nuclei (P). X400

Fig. 2e: Section in the liver of a third rat treated with chlorpyrifos for 4 weeks showing fatty infiltration (F), vacuolization of most cells, enlarged portal vein (PV), widened sinusoids (S) and leucocytic infiltration (Li). X400

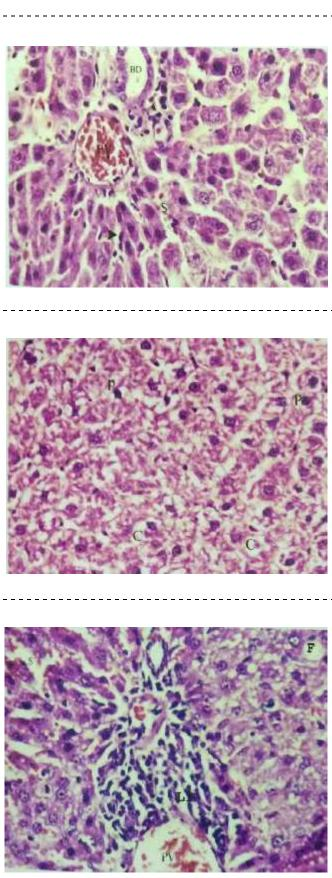

Fig. 2f: Section in the liver of a rat one week post-stopping chlorpyrifos showing slight improvement in the hepatic architecture but still enlarged central vein (CV), widened sinusoids (S) observed and activated Kupffer cells (arrowhead). X400

Fig. 3a: Section in the liver of a rat treated with ginseng and chlorpyrifos for 3 weeks showing a slight alteration in liver histology, somewhat normal organization of the hepatic tissue, nearly normal central vein (CV), but still widened sinusoids (S) and activated Kupffer cells (arrowhead). X400

Fig. 3b: Section in the liver of another rat treated with ginseng and chlorpyrifos for 3 weeks showing improvement in the histoarchitecture in comparison to that of rats treated with chlorpyrifos alone although some histological alterations were still present. X400

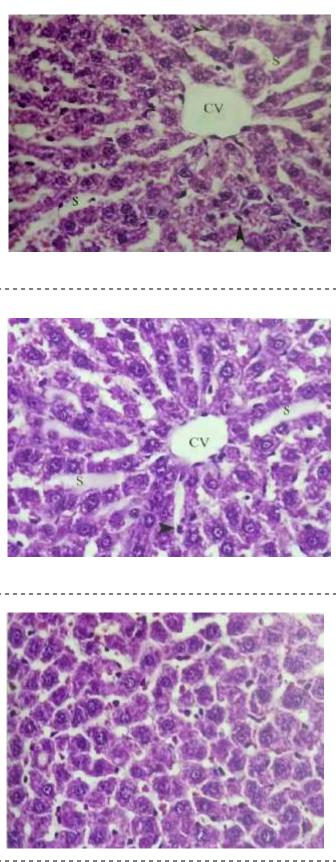

Fig. 3c: Section in the liver of a rat treated with ginseng and chlorpyrifos for 4 weeks showing improvement in hepatopcytes (H), better sinusoid spacing (S), binucleated cells (arrow) is observed. X400

- Fig. 3d: Section in the liver of another rat treated with ginseng and chlorpyrifos for 4 weeks showing the presence of slight leucocytic infiltration (Li), moderately enlarged central vein (CV), better sinusoid (S) spacing as well as noticeable improvement in hepatic architecture. X200
  - k s c e al g.
- Fig. 3e: Section in the liver of a rat one week post-stopping of ginseng and chlorpyrifos showing improvement in the hepatic structure, where hepatic cells appeared to be arranged in strands radiating from the central vein (C) and better sinusoids (S) spacing. X200

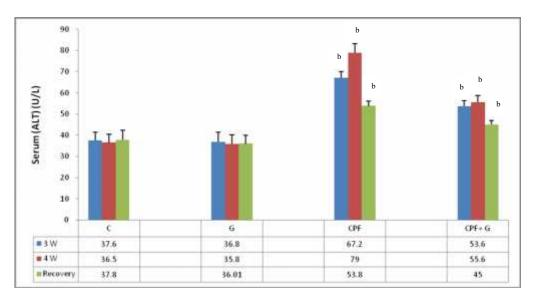

Fig. 4: Effect of chlorpyrifos or chlorpyrifos + ginseng on serum ALT

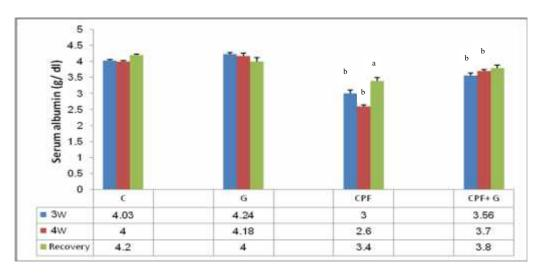

Fig. 5: Effect of chlorpyrifos or chlorpyrifos + ginseng on serum albumin

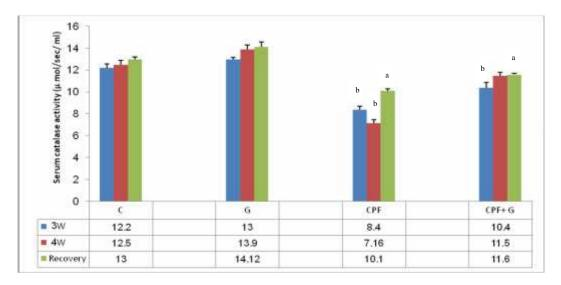

Fig. 6: Effect of chlorpyrifos, ginseng or both on serum CAT activity (µ mol/sec/ ml)

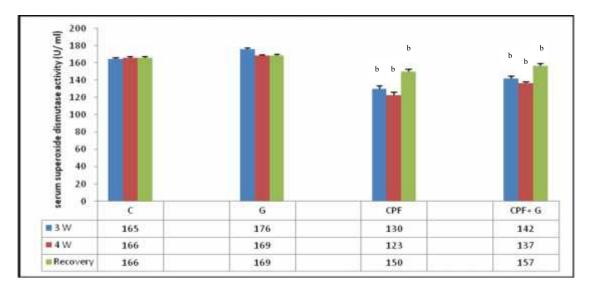

Fig. 7: Effect of chlorpyrifos or chlorpyrifos + ginseng on serum SOD

cells in rats. Srivastava et al. (2006) indicated hypertrophy leucocytic of nuclei in liver of freshwater catfish heteropneustes congestion and marked improvement in the structure of the fossilis treated with clorpyriphos for 48 hours. While, hepatocytes. In this concern, Jeong et al. (1997) indicated treatment for 72 hours caused vacuolar degeneration and 96 recovery of liver vacuolization induced by carbon h treatment induced rupture of cell walls and vacuolization. tetrachloride by red ginseng saponins administration. In addition, Sayim (2007) indicated that dimethoate caused Kemabonta and Akinhanmi (2013) indicated that brain, liver congestion, enlargement of the veins and sinusoids, liver, lung and kidney showed edema, inflammations, hepatocellular damage, necrotic changes and increased congestions, nephritis and necrosis by exposure to number of Kupffer cells, cytoplasmic vacuolization and chlorpyrifos and dichlorvos in addition to insignificant degeneration of liver cells' nuclei in rats. Moreover, Tripathi and Srivastav (2009) announced that 10 mg/kg phosphatase, creatinine and urea levels (P<0.05) except the chlorpyrifos induced dilation of sinusoids, hepatocytes vacuolation and degeneration and hyperchromatic and (P<0.05). hypertrophied nuclei. A recent study conducted by Ezzi et Regarding the effect of chlorpyrifos on ALT, there was al. (2015) confirmed the histotoxicity of chlorpyrifos on elevation in the enzyme level. Results obtained in this work liver tissue. The authors found that chlorpyrifos induced were strengthened by the work of many investigators. In histopathological alterations in liver parenchyma where this concern, Kossmann et al. (1997) found elevation in lymphoid infiltration observed in liver sections.

study was studied by other investigators against various that chlorpyrifos intoxication significantly increased xenobiotics. In this concern, Shim et al. (2009) found that activity of serum ALT while ginseng treatment improved ginsan, a polysaccharide extracted from *Panax ginseng* normal activities of the enzyme. These results are in prevents liver injury caused by carbon tetrachloride. Another study carried out by Li et al. in (2010) demonstrated the effectiveness of saponins from Panax *japonicas* in the treatment of alcohol-induced hepatic injury in mice. In the present work, administration of ginseng only to normal healthy rats did not cause any histopathological alterations in the liver tissue. These results are in complete accordance with the findings of Kitts and Hu (2000) who decided the safety of ginseng administration. Also, saponins isolated from the root of Panax notoginseng protective effects against CCl<sub>4</sub>- induced showed hepatotoxicity in mice and inhibit the progress of hepatic fibrosis in rats (Peng et al., 2009). Treatment of rats with ginseng and chlorpyriphos exhibited a moderate degree of improvement in liver histology compared with chlorpyrifos albumin in the serum.

sinusoids as well as an increase in number of binucleated only. There were marked decreases in the inflammatory infiltration, cytoplasmic vacuolization, increase in aspartate aminotransferase, alkaline alanine phosphatase which showed a significant increase

ALT in workers engaged in the production of The protective effect offered by ginseng in the present chlorphenvinfos. Also, results in the present study showed consistence with those obtained by Goel et al. (2000) who reported significant increase in the activity of ALT, AST and alkaline phosphatase by chlorpyrifos in rats. Begum et al. (2015) recorded significant increase in serum alkaline aspartate phosphatase, aminotransferase, alanine aminotransferase and uric acid and significant decrease in cholinesterase values in chlorpyrifos-treated indigenous chicken. Protective actions of other materials comparable to that provided by ginseng were demonstrated by many investigators. In this concern, Ncibi et al. (2008) indicated the efficacy of Opuntia ficus indica (cactus) extract in alleviating clorpyrifos-induced liver damage in male Swiss mice reflected by recovery of ALT, AST alkaline phosphatase, lactate dehydrogenase, cholesterol and

reduction in albumin level. This result agreed with the and CAT. In 2008, report of Peeples et al. (2005). This reduction could be attributed to changes in the protein and free amino acid metabolism and their synthesis in the liver (Ncibi et al., 2008). Similarly, El-Banna et al. (2009) recorded significant decrease in albumin by chlorpyrifos treatment. In addition, they observed that garlic reversed these parameters to control values. In this study, ginseng had similar action to garlic since administration of ginseng reversed the parameters to nearly normal values. In the present work, there was significant decrease in serum albumin levels and elevation in ALT induced by chlorpyrifos. Similar results were reported by Kalender et resulted in increase in the SOD and CAT activities when al. (2010) who found that malathion caused significantly lower serum albumin levels and significantly higher serum ALT and AST. In addition, Mohamed et al. (2010) recorded significant elevation in serum total bilirubin and These results are in agreement with those of Song et al. ALT and marked decrease in albumin level by repeated (2004) who found that ginsan, a polysaccharide isolated doses (17.8 mg/ kg bw) daily for 15 days of from Panax ginseng did not change serum ALT, AST, organophosphate profenofos.

increase in aspartate and alanine aminotransferases, ginseng on tert-butyl hydroperoxide (t-BHP)- induced alkaline phosphatase, and lactate dehydrogenase with hepatotoxicity of HepG2 cells in mice. Intraperitoneal and single or combined exposure of chlorpyrifos (1 mg/kg, b.w.) ten times of such doses orally. Significant increased oxidative damage of hepatocytes as indicated by increased (2007) indicated that pretreatment of rats with panax malondialdehyde levels with decrease in tissue ascorbate ginseng protected the liver from benzo[alpha] pyrene (BP)and catalase, superoxide dismutase, and glutathione induced hepatotoxicity as reflected by decrease of ALT peroxidase in groups treated with Supplementation of ascorbic acid restored the hepatic CCl4-treated rats, ginsenoside Rg1 administration dosespecific marker enzymes in blood following exposure to dependently chlorpyrifos. Uzun and Kalender (2013) recorded changes of serum ALT, AST, LDH and ALP levels, inhibited liver in serum total protein, albumin, aspartate aminotransferase, inflammation and reduced liver fibrosis scores. Rg1 alanine aminotransferase, alkaline phosphatase, lactate significantly increased the activities of antioxidant enzymes dehydrogenase, trigliceride, total cholesterol levels, (SOD, GSH-Px and CAT) and reduced MDA levels in liver hematological changes, superoxide dismutase, catalase, tissues. Recently, Ding et al. (2015) indicated that acute glutathione peroxidase, glutathione-S-transferase activities alcohol and malondialdehyde content in rat's liver tissues by increased serum activities of ALT and AST and hepatic chlorpyrifos with some protective effects offered by triglyceride level. These elevations were significantly catechin and quercetin.

The results of measuring the antioxidant enzymes in this work revealed that there was a significant decrease in the level of serum antioxidant enzymes, i.e. superoxide dismutase (SOD) and catalase (CAT) especially in chlorpyrifos-treated group. This result was similar to that of Gultekin et al. (2006) who found that chlorpyrifos caused a significant decrease in superoxide dismutase (SOD), catalase (CAT) and glutathione peroxidase. Also, Verma et al. (2007) showed that exposure to chlorpyrifos decreased the levels of serum SOD and catalase CAT. In addition, there was significant increase in the level of antioxidant enzymes, SOD and CAT activities in ginseng In conclusion, chlorpyrifos exerted deleterious effects on plus chlorpyrifos treated rats in comparison to chlorpyrifos treated rats only. These results are similar to those obtained by Kim and Park (2003) on human, that administration of Panax ginseng extracts increased the levels of serum and restored liver histology and biochemical parameters to antioxidant enzymes, superoxide dismutase (SOD) and nearly normal values. catalase (CAT) activities. Kim et. (2005) showed that

In the present study, chlorpyrifos administration caused administration of ginseng increase the levels of serum SOD Yu et al., found that oral administration of chlorpyrifos (63 mg/kg) to mice caused decrease in SOD and CAT while cell apoptosis, lipid peroxidation and DNA damage were increased. A study carried out by Basha and Poojary (2011) indicated a marked decrease in SOD and CAT activities after chlorpyrifos exposure.

Biochemically, ginseng administration plus chlorpyrifos significantly decreased the elevated levels of serum ALT activity in comparison to chlorpyrifos-treated rats. Similarly, albumin level increased by shared administration of both ginseng and chlorpyrifos. Ginseng plus chlorpyrifos compared to that received chlorpyrifos alone. According to results obtained in this work, ginseng seemed to have no effect on serum ALT and albumin in comparison to control. alkaline phosphatase activities, total bilirubin or albumin. Raina et al. (2015) indicated significant (P < 0.05) Lee et al. (2005b) studied the hepatoprotective effect of red oral administration of ginseng significantly inhibited the increase of ALT and AST activities. Similarly, Gum et al. chlorpyrifos. levels. Li et al. (2014) indicated that in alcohol- and marked suppressed the increases dramatically gavage significantly diminished by pretreatment with Panax notoginseng saponins at dose of 100 mg/kg or 300 mg/kg. Additionally, saponins suppressed the elevation of reactive oxygen species production and malondialdehyde content, reduced TNF- and IL-6 levels, restored glutathione level, enhanced the superoxide dismutase activity in liver, and abrogated cytochrome P450 2E1 (CYP2E1) induction. These data demonstrated that pretreatment with *Panax notoginseng* saponins protected against acute ethanol-induced liver injury, possibly through ameliorating hepatic lipid accumulation and reducing CYP2E1-mediated oxidative stress.

> liver tissue and increased serum ALT and decreased albumin, superoxide dismutase and catalase. Co-treatment with ginseng protected liver from most of these changes

#### **5. References**

Aaron, C.K. (2001): Organophosphates and Carbamates. Clin Toxicol. WB Saunders Company. Philadelphia: Pp:819-828.

Attele, A.S.; Zhou, Y.P.; Xie, J.T.; Wu, J.A.; Zhang, L.; Dey, L.; Pugh, W.; Rue, P.A.; Polonsky, K.S. and Yuan, C.S.(2002): Antidiabetic effects of Panax ginseng berry extract and the identification of an effective component. Diabetes, 51:1851-1858.

Basha, P.M. and Poojary, A. (2011): Chlorpyrifos induced region specific vulnerability in rat CNS and modulation by age and cold stress: an interactive study. Neurochem. Res., 36:241-294.

Baskin, S.I. and Whitmer, M.P. (1992): Cardiac effects of anticholiesterase agents. Clinical and experimental toxicology of organophosphates and carbamates. Butter Worth, Heinemann, Oxford, Pp.: 135-144.

Bastianetto, S.; Zheng, W.H. and Quirion, R. (2000): The Ginkgo biloba extract (EGb 761) protects and rescues hippocampal cells against nitric oxide-induced toxicity: involvement of its flavonoid constituents and protein kinase. C.J. Neurochem., 74: 2268- 2277.

Begum, S.A.; Upadhyaya, T.N.; Rahman, T.; Pathak, D.C.; Sarma, K.; Barua, C.C. and Bora, R.S. (2015): Hematobiochemical and pathological alterations due to chronic chlorpyrifos intoxication in indigenous chicken. Indian J. Pharmacol., 47(2): 206-211.

Bright, J.E.; Inns, R.H. and Tuckwell, N.J. (1991): A histochemical study of changes observed in mouse diaphragm after organophosphate poisoning. Hum. Exp. Toxicol., 10: 9-14.

Cemek, M.; Buyukuroglu, M.E.; Yurumwz, Y.; Yavuz, Y.; Aslan, A.; Buyukben, A. and Aymelek, F. (2010): Tissue trace and major element levels in organophosphate insecticide fenthion (Lebaycids) toxicity in rats. Prophylactic and therapeutic effect of exogenous melatonin. Ecotoxicol Environ Safety, 73: 206-212.

Clark, R.F. (2002): Insecticides: organic phosphorus compounds and carbamates. In Goldfrank, L.R., Flomenbaum, N.E., Lewin, N.A., Howland, M.A., Hoffman, R.S., Nelson, L.S., eds. Goldfrank's  $7^{th'}$ Toxicological Emergencies. ed. McGraw-Hill Professional; New York: Pp.: 1346-1360.

De-Blaquiere, C. E.; Waters, L.; Blain, P.G. and Williams, F.W. (2000): Eletrophysiological and biochemical effects of single and multiple doses of the organophosphate diazinon in the mouse. Toxicol. Appl. Pharmacol., 166:81-91.

Ding, R.B.; Tian, K.; Cao, Y.W.; Bao, J.L.; Wang, M.; He, C.; Hu, Y.; Su, H. and Wan, J.B. (2015): Protective effect of panax notoginseng saponins on acute ethanol-induced liver injury is associated with ameliorating hepatic lipid accumulation and reducing ethanol-mediated oxidative stress. J. Agric. Food Chem., 63(9):2413-2422.

El-Banna, S.G.; Attia, A.M.; Hafez, A.M. and Elkazaz, S.M. (2009): Effect of garlic consumption on blood

lipid and oxidant/ antioxidant parameters in rat males exposed to chlorpyrifos. Slovak. J Anim. Sci., 3:111-117.

El-Durssi, I.S.H.; El-Awami, I.O.S.; Mahmoud, G.S. and Benkhaial, F.A. (2006): Histopathological changes in albino rats due to chlorpyrifos. Ninth Arab Congress of Plant Protection (19-23 Nov.) Damascus, Syria.

Ezzi, L.; Belhadj Salah, I.; Haouas, Z.; Sakly, A.; Grissa, I.; Chakroun, S.; Kerkeni, E.; Hassine, M.; Mehdi, M. and Ben Cheikh, H. (2015): Histopathological and genotoxic effects of chlorpyrifos in rats. Environ. Sci. Pollut. Res. Int. Epub ahead of print.

Fukuyama, T.; Tajima, Y.; Ueda, H.; Hayashi, K.; Shutoh, Y.; Harada, T. and Kosaka, T. (2009): Allergic reaction induced by dermal and/ or respiratory exposure to low-dose phenoxyacetic acid, organophosphorus and carbamate pesticides. Toxicology, 261:152-161.

Galloway, T. and Handy, R. (2003): Immunotoxicity of organophosphorus pesticides. Ecotoxicology, 12:345-363.

Gilani, A.H. and Rahman, A.U. (2005): Trends in ethnopharmocology. J Ethnopharmacol., 100:43-49.

Goal, A. and Dhawan, D.K. (2001): Zinc supplimentation prevents liver injury in chlorpyrifos-treated rats. Biol. Trace Elem Res., 82:185-200.

Goel, A.; Chauhan, D.P. and Dhawan, D.K. (2000): Protective effects of zinc in chlorpyrifos induced hepatotoxicity a biochemical and trace elemental study. Biol. Trace Elem Res., 74: 171-183.

Goel, A.; Dani, V. and Dhawan, D.K. (2005): Protective effects of zinc on lipid peroxidation, antioxidant enzymes and hepatic histoarchitecture in chlorpyrifosinduced toxicity. Chem. Biol. Interact., 156:131-140.

Goel, A.; Dani, V. and Dhawan, D.K. (2007): Zinc mediates normalization of hepatic drug metabolizing enzymes in chlorpyrifos-induced toxicity. Toxicol. Lett., 169: 26-33.

Gultekin, F.; Patat, S.; Akca, H.; Akdogan, M. and Attuntas, I. (2006): Melatonin can suppress the cytotoxic effects of chlorpyrifos on human hep G2 cell lines. Hum. Exp. Toxicol., 23:47-55.

Gum, S.I.; Jo, S.J.; Ahn, S.H.; Kim, S.G.; Kim, J.T. and Shin, H.M. (2007): The potent protective effect of wild ginseng (*Panax ginseng* C.A. Meyer) against benzo[alpha]pyrene-induced toxicity through metabolic regulation of CYP1A1 and GSTs. J. Ethnopharmacol. 112: 568-576.

Gunther, F.A and Jeppson, L.R.(1960): Modern insecticides and world food production. Chapman and Hall, Ltd, New York, Pp. 22-29.

Handy, R.D.; Abd-El Samei, H. A.; Bayomy, M.F.F.; Mahran, H.A.; Abdeen, A.M. and El-Elaimy, E.A. (2002): Chronic diazinon exposure: pathologies of spleen, thymus, blood cells and lymph nodes are modulated by dietary protein or lipid in the mouse. Toxicology, 172:13-34.

Jeong, T.C.; Kim, H.J.; Park, J.I.; Ha, C.S.; Park, J.D.; Kim, S.I. and Roh, J.K. (1997): Protective effects of red ginseng saponins against carbon tetrachloride-induced

63:136-140.

Kalender, S.; Uzun, F.G.; Durak, D.; Demir, F. and Alcohol., 45:320-331. Kalender, Y. (2010): Malathion-induced hepatotoxicity in 48: 633-638.

and A-esterase activities during maturation and aging. Relationship to the toxicity of chlorpyrifos and parathion in rats. Toxicol. Sci., 58: 282-289.

(2004): Interactive toxicity of the organophosphorus 4<sup>th</sup> ed. New York, McGraw Hill. insecticides chlorpyrifos and methyl parathion in adult rats. Toxicol. Pharmacol., 196: 183-190.

Toxicological effects of chlorpyrifos, Dichlorvos and alpha induced by hyperbaric oxygen: evidence for an antioxidant cypermethrin on adult albino mice, Mus musculus. PAT, 9 (2): 1-17.

Bedirli, A.; Akkaya, T.; Sakrak, O. and Pasaoglu, H. Zhang, L. (2006): The common insecticides cyfluthrin and (2007): Effects of acute fenthion toxicity on liver and chlorpyrifos alter the expression of a subset of genes with kidney function and histology in rats. Turk. J. Med. Sci., 37: 281-288.

Khogali, F.A.; Sheikh, J.B.; Abdel Rahman, S.; Abdel Histopathological and hematological effects of dimethoate 40EC on some organs of albino mice. J. King Saud Univ., 18:73-87.

Kidd. H. and Agrochemicals Handbook. 3<sup>rd</sup> ed. Royal Society of Chemistry Information Services, Cambridge, UK, Pp. 10-12.

Kim, S.H. and Park, K.S. (2003): Effects of panax Res., 48: 511-513.

Kim, S.H.; Park, K.S.; Chang, M.J. and Sung, J.H. liver. Food Chem. Toxicol., 46:797-802. (2005): Effects of Panax ginseng extract on exercise-178-182.

Kitts, D.D. and Hu, C. (2000): Efficacy and safety of ginseng. Public Health Nutrition, 3:473-485.

Biochemical evaluation of the liver function in workers employed at the production of chlorphenvinfos, Przegal. (2004): Lek., 54:712-715.

Lee, H.U.; Bae, E.A.; Han, M.J.; Kim, N.J. and Kim, D.H. (2005a): Hepatoprotective effect of ginsenoside Rb and compound K on tert-butyl hydroperoxide-induced liver Panax ginseng C.A. Meyer, Eur. Urol. Suppl., 3:365-366. injury. Liver Int., 25:1069-1073.

(2005b): Hepatoprotective effect of 20(S)-ginsenoside Rh2 on tert-butyl butyl hydroperoxide-induced liver injury. Biol. Pharm. Bull., 28: 1992-1994.

Li, H. and Zhang, S. (2002): In vitro cytotoxicity of the organophosphorus insecticide methylparathion to FG-9.307. The gill cell line of flounder (Paratichthys fibrotic effect of Panax notoginseng saponins and serum olivaceus). Cell. Biol. Toxicol., 18:235-241.

Li, Y.G.; Ji, D.F.; Zhong, S.; Shi, L.G.; Hu, G.Y. Commun., 388:31-34. and Chen, S. (2010): Saponins from Panax japonicus

hepatotoxicity in Sprague Dawley rats. Planta Med., protect against alcohol-induced hepatic injury in mice by up-regulating the expression of GPX3 and SOD3. Alcohol

Li, J.P.; Gao, Y.; Chu, S.F.; Zhang, Z.; Xia, rats: the effects of vitamins C and E. Food Chem. Toxicol., C.Y.; Mou, Z.; Song, X.Y.; He, W.B.; Guo, X.F. and Chen, N.H. (2014): Nrf2 pathway activation contributes to anti-Karanth, S. and Pope, C. (2000): Carbosylesterase fibrosis effects of ginsenoside Rg1 in a rat model of and CCl4-induced hepatic alcoholfibrosis. Acta Pharmacol Sin., 35(8):1031-1044.

Lillie, R.D. and Fulmer, H.M. (1976): Karanth, S.; Liu, J.; Olivier, J.K. and Pope, C. Histopathological Technique and Practical Histochemistry.

Maffei Facino, R.; Carini, M.; Aldini, G.; Calloni, M.T. and Berti, F. (1999): Panax ginseng administration in Kemabonta, K. A. and Akinhanmi, F.O. (2013): the rat prevents myocardial ischemia-reperfusion damage intervention. Planta Med., 5:614-619.

Mense, S.M.; Sengupta, A.; Lan, C.; Zhou, M.; Kerem, M.; Bedirli, N.; Gurbus, N.; Ekinci, O.; Bentsman, G.; Volsky, D.J.; Whyatt, R.M.; Perera, F.P. and diverse functions in primary human astrocytes. Toxicol. Sci., 93:125-135.

Miyazaki, S. and Hodgson, G.C. (1972): Chronic Rahim, A. and Daghestani, M.H. (2005): toxicity of dursban and its metabolite 3, 5, 6-tricholoro-2pyridinol in chickens. Toxicol. Appl. Pharmacol., 23:391-398.

> Mohamed, A.M.; Metwally, N.S.; Mohamed, S.M. James, D.R. (1991): The and Hassan, E.M. (2010): Protective capacity of butanolic extract of myoporum laetum against oxidative stress and immune disorder induced tissue damage in profenofos intoxicated rats. Inter. J. Acad. Res., 2:146-157.

Ncibi, S.; Ben Othman, M.; Akacha, A.; Krifi, M.N. ginseng extract on lipid metabolism in humans. Pharmacol. and Zourgui, L. (2008): Opuntiaficus indica extract protects against chlorpyrifos-induced damage on mice

Newcombe, D.S. (1992): Immune surveillance, induced oxidative stress. J. Sports Med. Phys. Fitness, 45: organophosphorus exposure and lymphomagenesis. Lancet, 339: 539-541.

Palmer, W.E.; Bromley, P.T. and Brandenburg, R.L. (2007): Wild life and pesticides-peanuts. North Carolina Kossmann, S.; Cierpka, E. and Szwed, Z. (1997): Cooperative. Extension Service AG., 463-465.

Park, H.S.; Moon, D.G.; Kim, J.J. and Cheon, J. Development of the novel anti-cancer immunotherapy for human prostate cancer: In vivo characterization of an immunotropic and anti-cancer activities of the new polysaccharide from the leaves of

Peeples, E.S.; Schopfer, L.M.; Duysen, E.G.; Lee, H.U.; Bae, E.A.; Han, M.J. and Kim, D.H. Spaulding, R.; Voelker, T.; Thompson, C.M. and Lockridge, O. (2005): Albumin, a new biomarker of organophosphorus toxicant exposure, identified by mass spectrometry. Toxicol. Sci., 83:303-312.

> Peng, X.D.; Dai, L.L.; Huang, C.Q.; He, C.M.; Yang, B. and Chen, L.J. (2009): Relationship between anticytokines in rat hepatic fibrosis. Biochem. Biophys. Res.

Pimental, J.M. and Dacosta, C. (1992): effects of the organophosphates on the heart. In: Clinical and M.Y. (2002): Effects of red ginseng upon postoperative Experimental Toxicology of organophosphates and immunity and survival in patients with stage III gastric carbamates. Buttr Worth, Heinemann (ed). Oxford, Pp. cancer. Amwrican J. Chin. Med., 30:483-494. 145-148.

Question, Environment, Economics and Ethics. Routledge, Chapman and Hall. Inc., New York, London.

of ginseng in medicine: perspectives on CNS disorders. role of quercetin and catechin. Food Chem. Toxicol., Iranian J. Pharmacol. & Therapeutics. 3: 30-40.

Raina, R.; Baba, N.A.; Verma, P.K.; Sultana, M. and Singh, Μ. (2015): Hepatotoxicity by subchronic exposure of fluoride and chlorpyrifos in extract G115 in two rodent models of Parkinson's disease. Wistar rats: Mitigating effect of ascorbic acid. Biol. Trace. Exp. Neurol., 184:21-29. Elem. Res., 166(2):157-162.

(1992): Immunotoxic effects of anticholinesterase In: by antioxidant vitamins. Pest. Biochem. Physiol., 88:191-Clinical and Experimental Toxicology of organophosphates and carbamates. Butter Worth, Heinemann (ed). OXford. Pp. 211-222.

and histopathological changes in the liver of rats. Exp. Toxicol. Pathol., 59:237-243.

Shim, J.Y.; Kim, M.H.; Kim, H.D.; Ahnn, J.Y.; Yun, Y.S. and Song, J.Y. (2009): Protective action of the immuno modulator ginsan against carbon tetrachlorideinduced liver injury via control of oxidative stress and the inflammatory response. Toxicol. Appl. Pharmacol., 242:318-325.

Shin, H.R.; Kim, J.Y.; Yun, T.K.; Morgan, G. and Vaini, O.H. (2000): The cancer-preventive potential of panax ginseng: a review of human and experimental evidence. Cancer causes and Control, 11:565-576.

Venkatraman, S. (2006): Effects of dimethoate (O,Odimethyl S-methyl carbamoyl methyl phosphorodithioate) and ethanol in antioxidant status of liver and kidney of 121.

Smegal, D.C. (2000): Human Health Risk natural products. J. Toxicol. Sci., 16:53-62. Assessment-Chlorpyrifos. U.S. Environmental Protection Agency, Office of Prevention, Pesticides and Toxic Substances, Office of Pesticide Programs, Health Effects Division, U.S. Government Printing Office: Washington, (2008): Protective effects of total saponins from stem and DC., Pp. 1-131.

Snedecor, G.W. and Cochran, W.G. (1980): Statistical methods. 7<sup>th</sup> ed. Lowa State University Press. Ames.

Srivastava, S.K.; Twari, P.R. and Srivastav, A.K. (2006): Histological alterations in liver architecture of a Chemistry Pharmacology and Applications. Harwood fresh water cat fish, Heteropneustes fossilis after Academic Publishers, Amsterdam. chlorpyrifos exposure. Wiley Inter Science, 18:279-281.

Suh, S.O.; Kroh, M.; Kim, N.R.; Joh, Y.G. and Cho,

Tripathi, S. and Srivastav, A.K. (2009): Liver profile Pimentel, D. and Lehman, H. (1993): The Pesticide of rats after long term ingestion of different doses of chlorpyrifos. Pest. Biochem. Physiol., 97:60-65.

Uzun, F.G. and Kalender, Y. (2013): Chlorpyrifos Radad, K.; Gille, G. and Rawsch, W.D. (2004): Use induced hepatotoxic and hematologic changes in rats: the 55:549-556.

> Van Kampen, J.; Robertson, H.; Hagg, T. and induced Drobitch, R. (2003): Neuroprotective actions of the ginseng

Verma, R.S.; Mehta, A. and Srivastava, N. (2007): Rodgers, K.E.; Devens, B.H. and Jmamura, T. In vivo chlorpyrifos induced oxidative stress: Attenuation 196.

(1992): Wedin, G.P. Nephrotoxicity of anticholinesterase. In: Clinical and Experimental Sayim, F. (2007): Dimethoate-induced biochemical Toxicology of Organophosphates and Carbamates. Oxford: Butter Worth, Heinemann, Pp. 195-202.

> Wood, W.B.; Roh, B.L. and White, R.B. (1964): Cardiovascular actions of Panax ginseng in dogs. Jpn. J. Pharmacol., 14:284-294.

> Wu, X.G. and Zhu, D. H. (1990): Influence of ginseng upon the development of liver cancer induced by diethylnitrosamine in rats. J. Tongji Med. Univ., 10: 141-145.

> Xie, J.T.; Mchendale, S. and Yuan, C. S. (2005): Ginseng and diabetes. Am J. Chin Med., 33:397-404.

Yu, F.; Wang, Z.; Ju, B.; Wang, Y.Q.; Wang, J. and Bai, D. (2008): Apoptotic effect of organophosphorus Sivapiriya, V.; Jayanthisakthisekaran, J. and insecticide chlorpyrifos on mouse retina in vivo via oxidative stress and protection of combination of vitamins C and E. Exp. Toxicol. Pathol., 59: 415-423.

Yun, T.K. (1991): Usefulness of medium-term experimental mice. Pesticide Biochem. Physiol., 85:115- bioassay determining formations of pulmonary adenoma in NIH(GP) mice for finding anticarcinogenic agents from

> Yun, T.K. (2001): Panax ginseng- a non-organspecific cancer preventive. Lancet Oncology, 2:49-55.

> Zhang, Q.H.; Wu, C.F.; Duan, L. and Yang, J.Y. leaf of Panax ginseng against cyclophosphamide-induced genotoxicity and apoptosis in mouse bone marrow cells and peripheral lymphocyte cells. Food Chem. Toxicol., 46:293-302.

> Zhu, Y.P. (1998): Chinese Materia Medica: